

1/10

FIG. 1

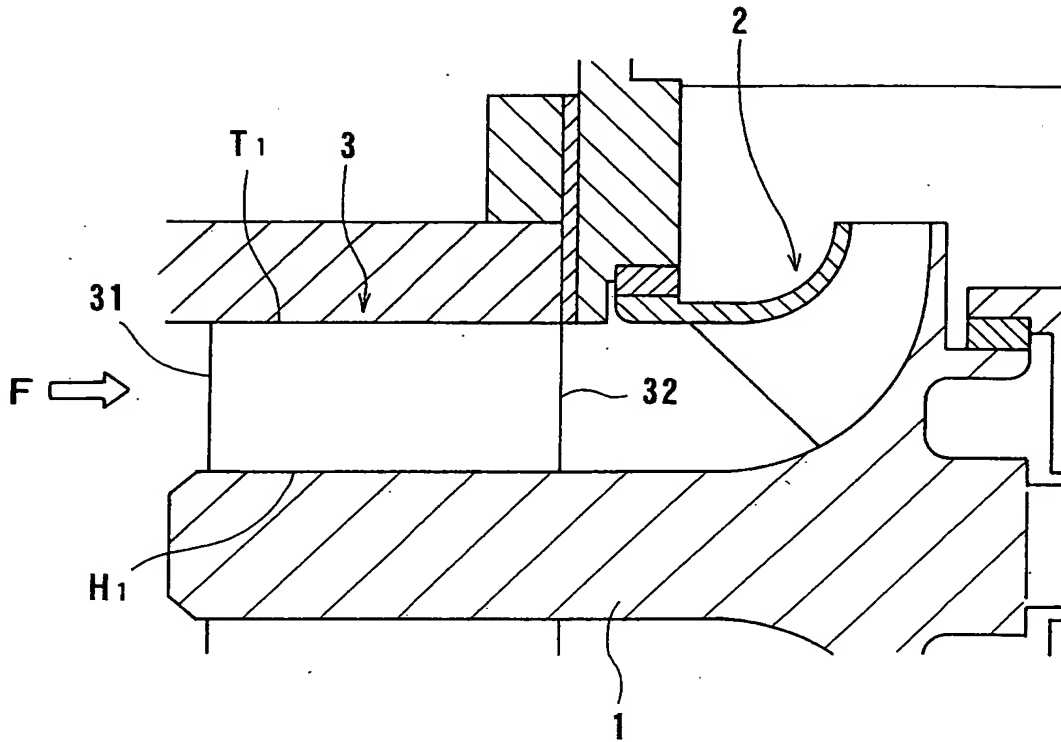

FIG. 2

DOWNSTREAM OF REGION IN THE VICINITY OF THROAT





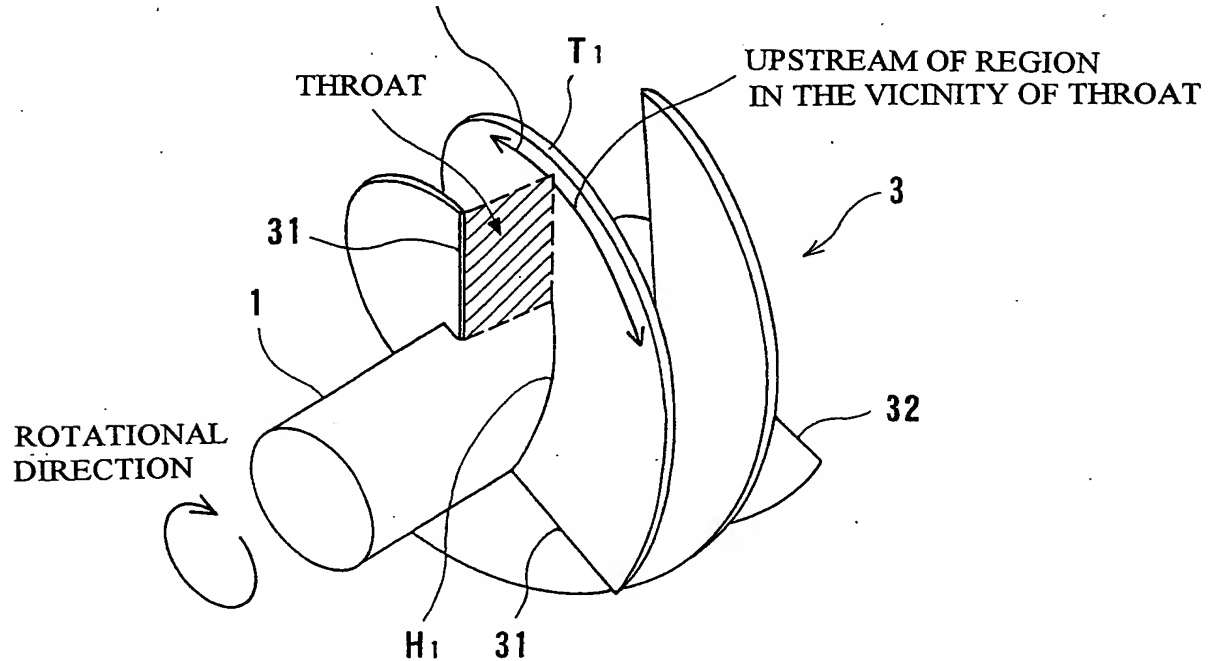

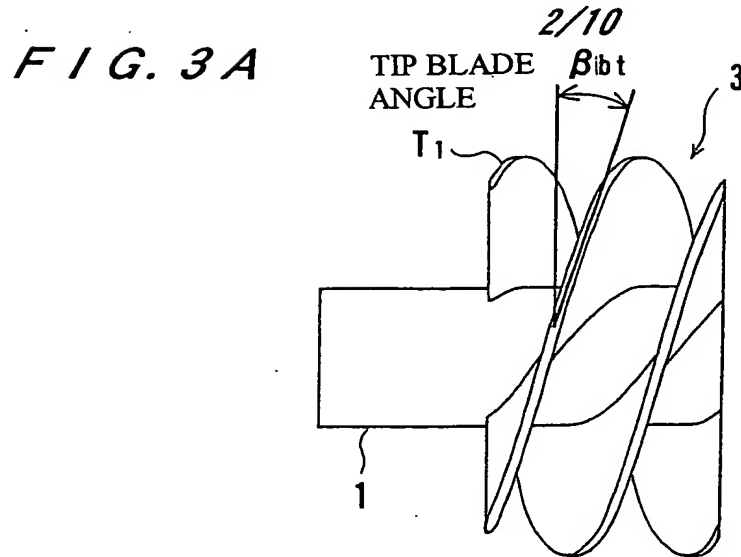

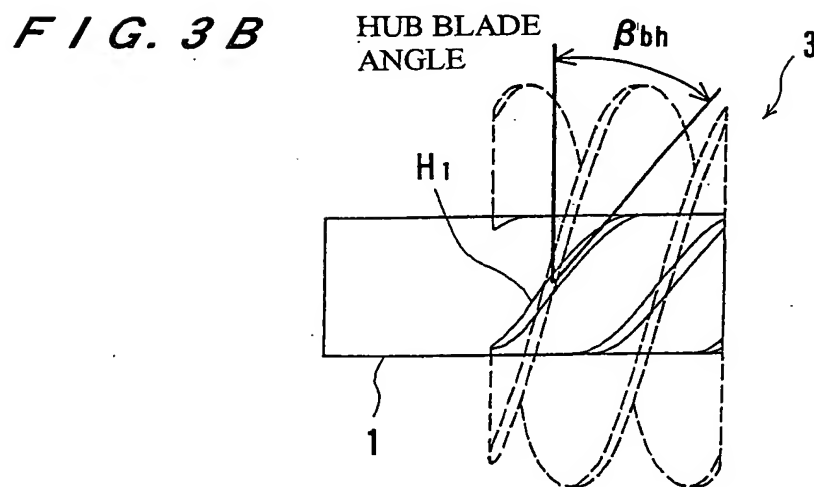

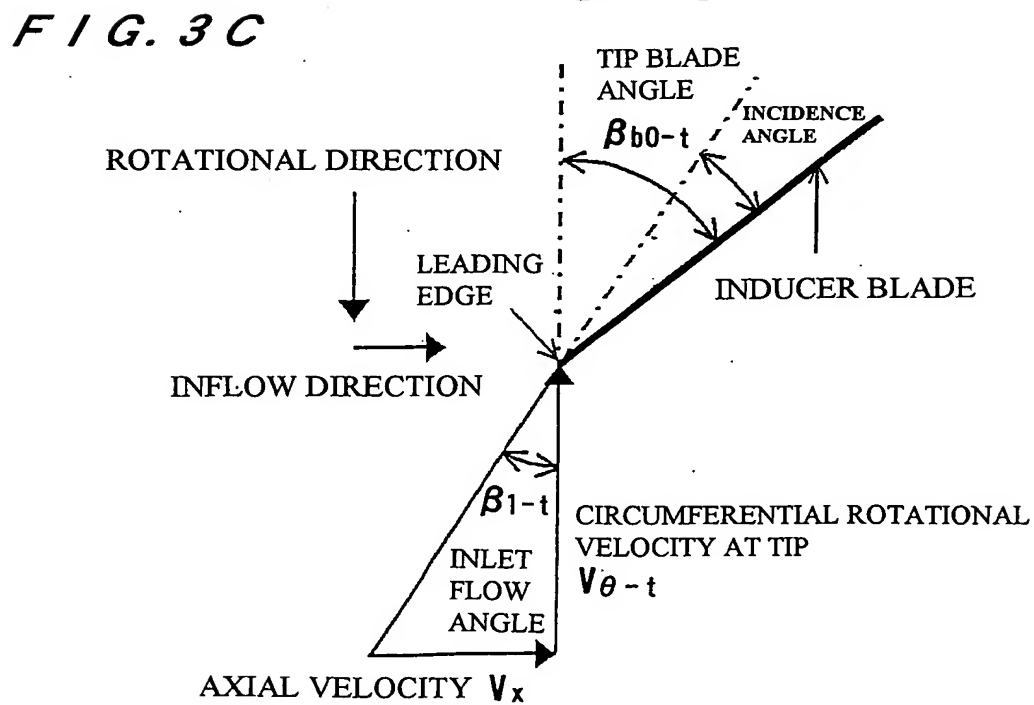

3/10

FIG. 4A

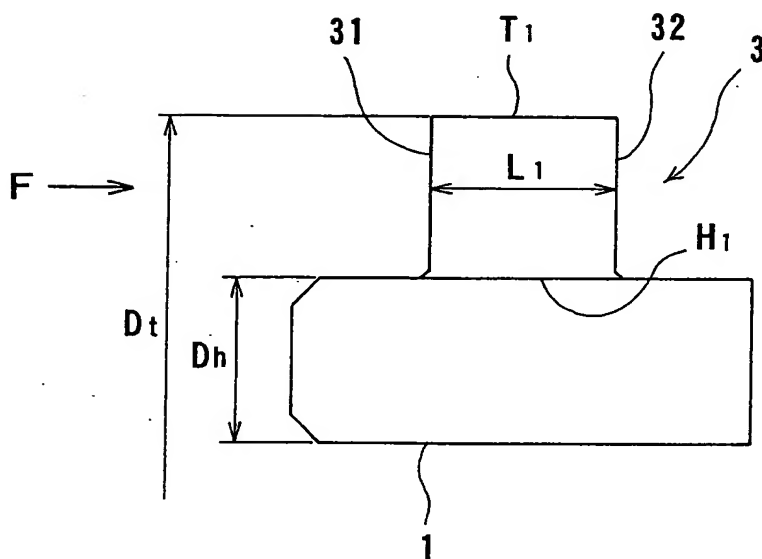

FIG. 4B



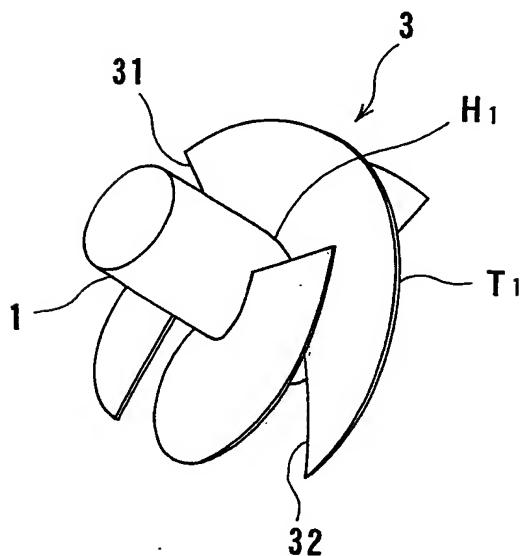

4/10

FIG. 5A

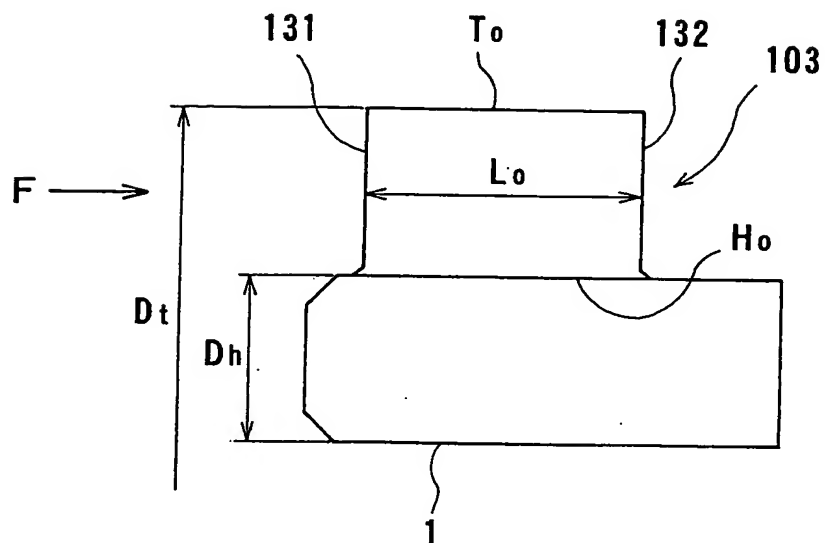

FIG. 5B



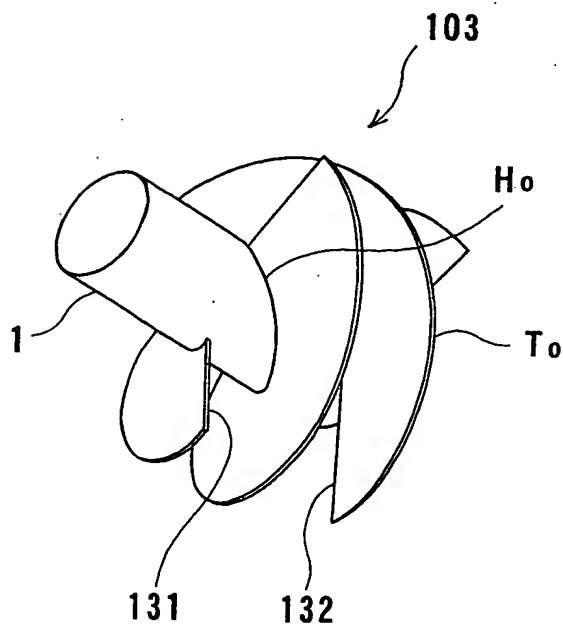

5/10

FIG. 6A

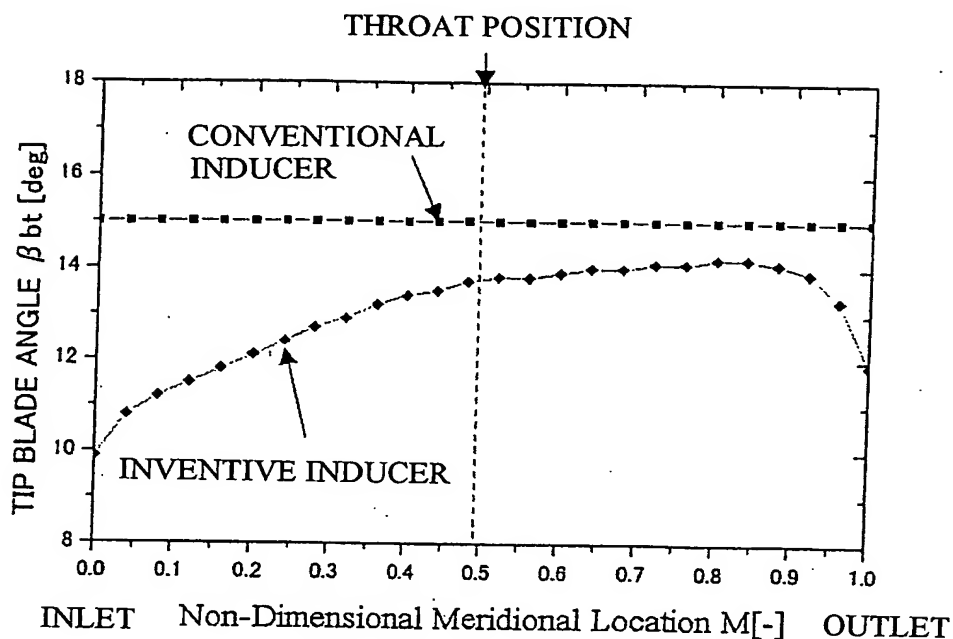

FIG. 6B



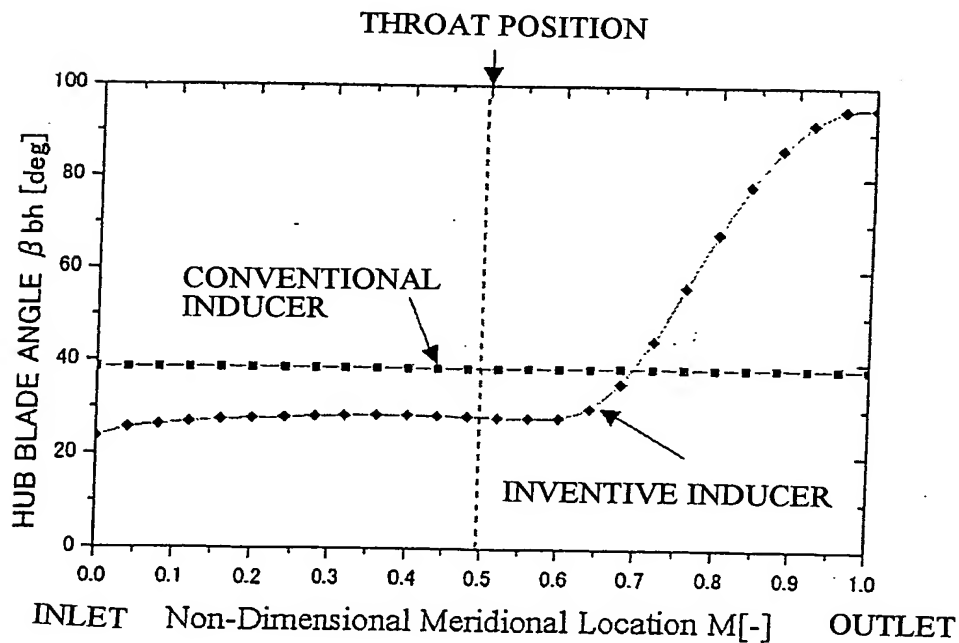

6/10

FIG. 7A

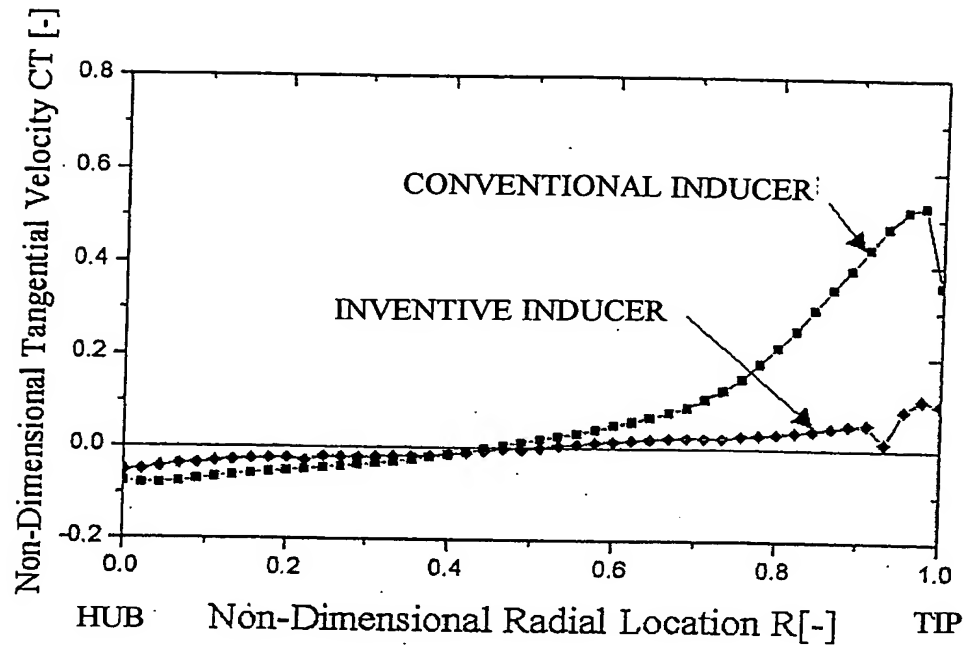

FIG. 7B



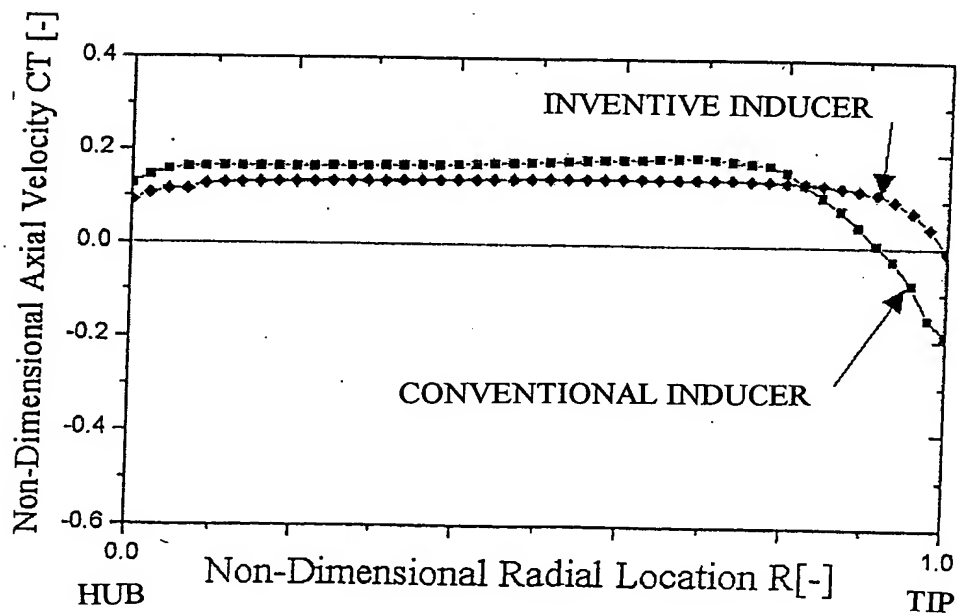

7/10

FIG. 8A

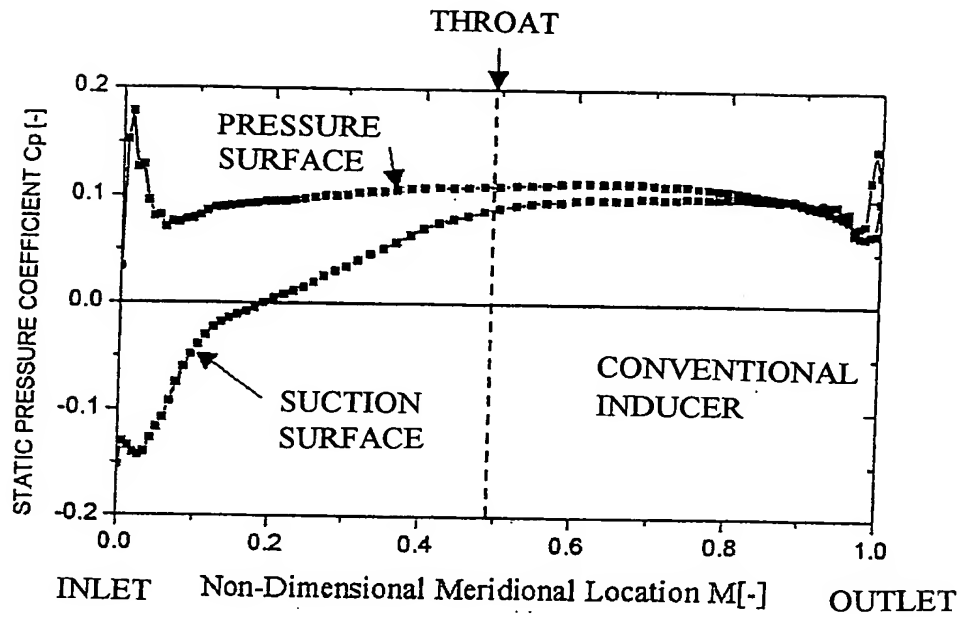

FIG. 8B



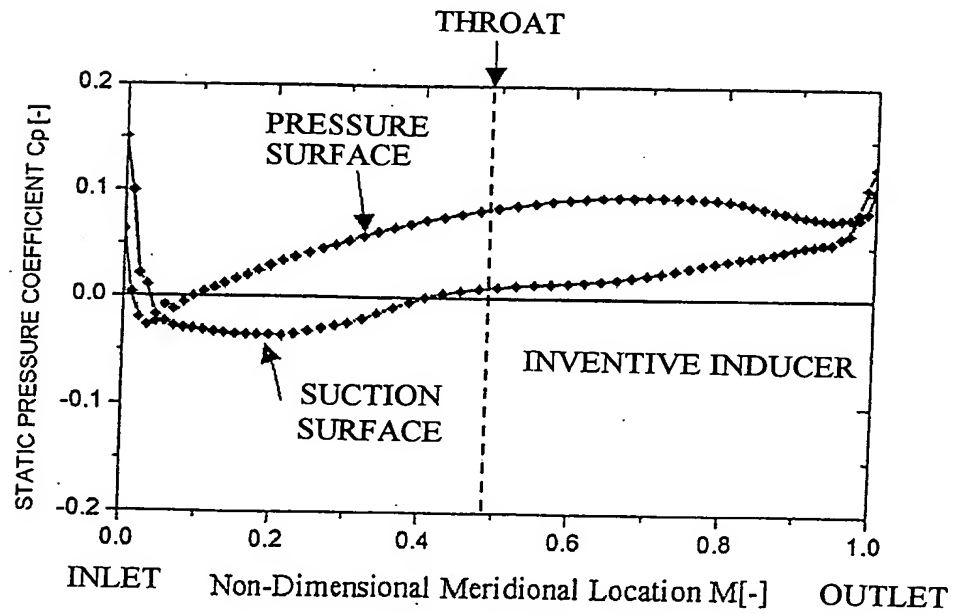

8/10

FIG. 9A

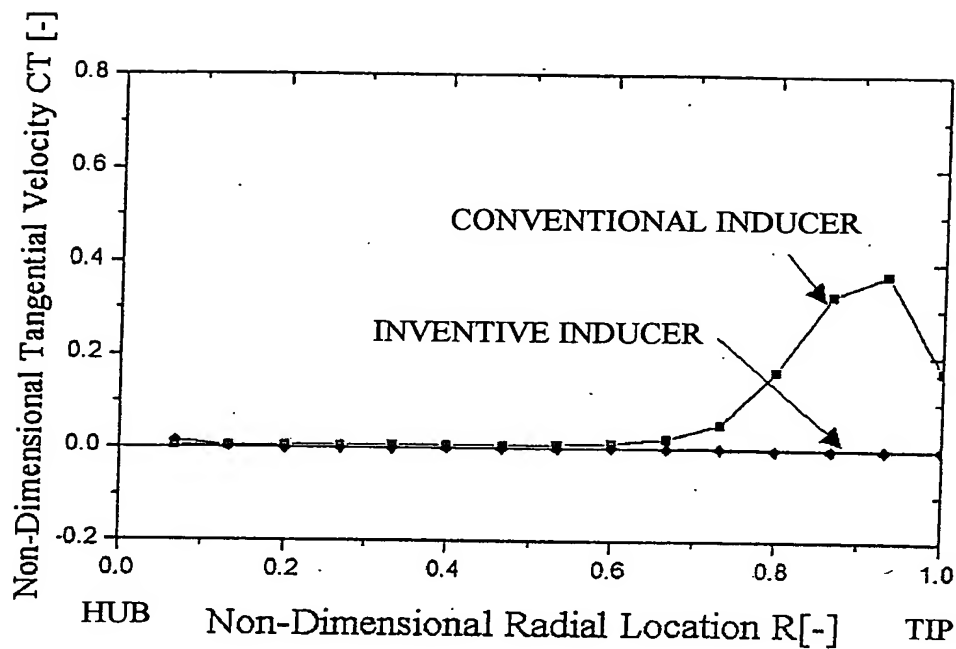

FIG. 9B



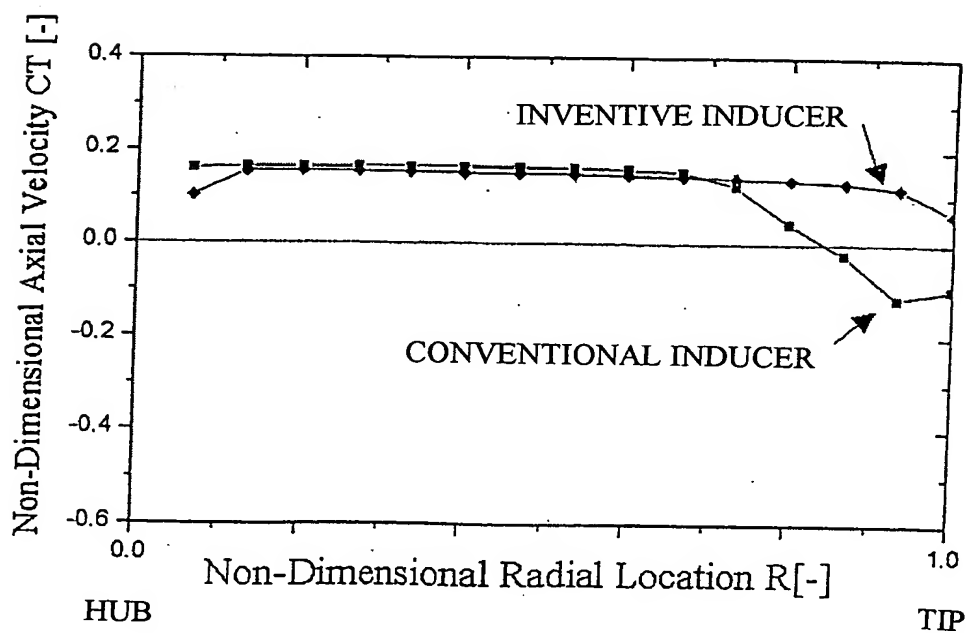

9/10

FIG. 10



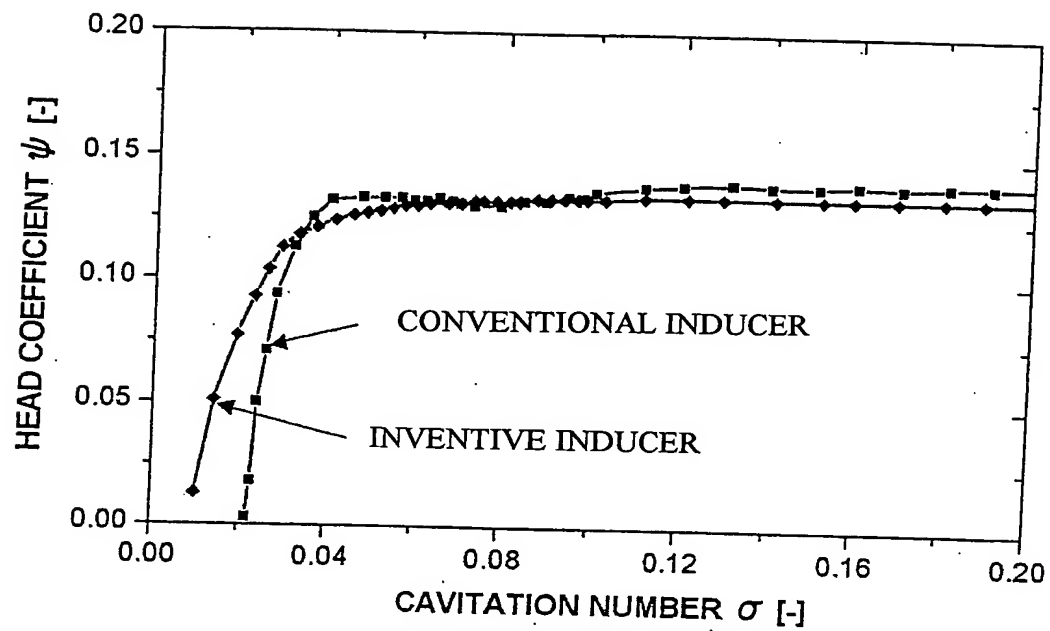

10/10

FIG. 11A

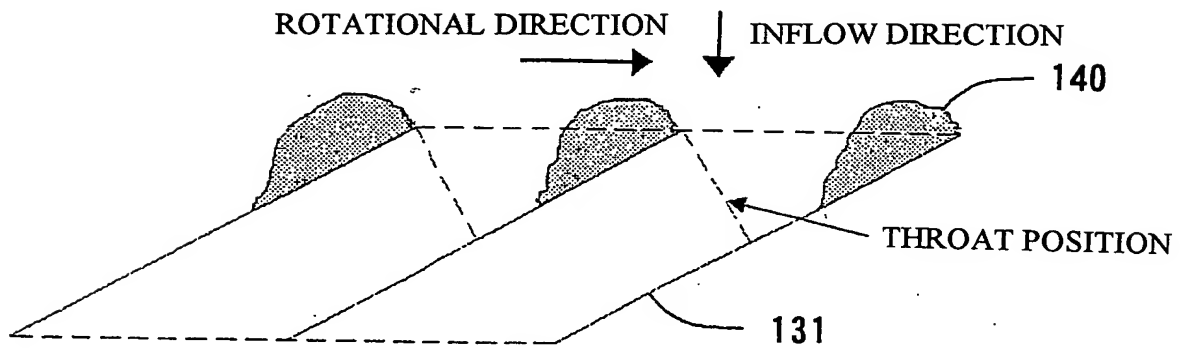

FIG. 11B

